

Diagnostic Accuracy Of MRI In SLAP Tears: A Radiological-Surgical Comparative Study



Dr. Nidarshan.J^{1*}, Dr. G. Murugan²

^{1*}M.D Radiodiagnosis, Junior resident, Sree Balaji Medical College and Hospital, Chennai, Tamil Nadu

²Professor and HOD, Department of Radiodiagnosis, Sree Balaji Medical College and Hospital, Chennai, Tamil Nadu

Abstract

Repeated overhead movements and traumatic injuries of the shoulder cause Superior Labral Anterior-Posterior (SLAP) tears that cause shoulder pain, instability and decreased range of motion. Middle-aged patients between 40 to 50 years old have difficulty diagnosing SLAP tears because their symptoms are similar to other shoulder conditions. MRI is used to diagnose SLAP tears because it provides detailed images that can differentiate between partial and full-thickness tears. MRI technology allowed scientists to study a 42-year-old patient who may have SLAP tears. Surgical examination confirmed MRI findings, with the patient having a type II SLAP tear with detached labrum. MR has been used to detect SLAP tears with 92% sensitivity and specificity at a sensitivity of 92% specificity of 89%. In this particular medical case, medical professionals are unable to use MRI because of standard treatment limitations and are therefore forced to use MRI for vital clinical decision making. MRI is the best diagnostic method for middle-aged patients with SLAP tears, according to the research.

Keywords: SLAP tears, MRI, diagnostic accuracy, shoulder instability, arthrography

Introduction

The Superior Labral Anterior-Posterior (SLAP) tear injuries of the shoulder joint depend on the superior labrum to maintain stability during movements. Overhead repetitive movements and direct trauma cause SLAP tears that result in pain, instability and decreased range of motion (Charles *et al.*, 2018). Middle-aged patients between 40 and 50 years of age have difficulty in the diagnosis of these tears because their symptoms are similar to rotator cuff tendinopathy and shoulder impingement syndrome (Kütük *et al.*, 2020). The 42-year-old patient with shoulder joint pain during overhead movements, joint instability sensations, and audible joint noises is shown to have SLAP tear symptoms (Mathew *et al.*, 2018). People between 40 to 50 years of age are usually seen with SLAP tears as they are engaged in overhead sports and demanding physical labour. Regardless of traumatic incidents, joint deterioration from the natural ageing process of the shoulders increases the risk of labrum tears (Varacallo *et al.*, 2023).

But SLAP tears cannot be diagnosed with standard clinical tests because their symptoms are similar to other shoulder conditions. MRI technology is the main noninvasive diagnostic tool for SLAP tears as it creates detailed images of soft tissues such as the labrum, tendons and ligaments (Rixey *et al.*, 2023). The combination of MRI with contrast administration through MR arthrography elevates both the detection precision and accuracy of SLAP tears, thus enabling clinicians to assess tear extent and location. MRI proves essential for this application because it enables healthcare providers

to distinguish partial from full-thickness tears and detect rotator cuff pathology that frequently affects middle-aged patients (Phillips *et al.*, 2013). The diagnostic value of MRI becomes essential for 42-year-old patients because it separates normal ageing changes from actual disease processes. Middle-aged patients commonly experience traumatic and degenerative shoulder conditions, so MRI provides precise evaluation, which helps doctors select proper treatment approaches (Symanski *et al.*, 2017). The diagnostic potential of MRI relies on different components, such as imaging protocols and radiologist skill levels, together with specific characteristics of SLAP tears. Doctors use MRI to determine which treatment approach is best for each patient (Murakami *et al.*, 2018). Limitations of MRI in its diagnostic effectiveness include the inability to detect small or subtle SLAP tears, and interpretation of results is subject to subjective evaluation (Boutin *et al.*, 2018). In order to manage patients, healthcare providers need to analyze MRI results in combination with clinical symptoms and surgical outcomes. To diagnose SLAP tears, MRI scans were used to evaluate an adult patient of 42 years of age, and the results were validated by surgical examination. It develops advanced diagnostic procedures and treatment selection methods for middle-aged patients with degenerative and traumatic conditions based on MRI diagnostic methods. The results enabled medical practitioners to select the best treatment option for SLAP tear-related shoulder pain.

CASE PRESENTATION

The patient was a 42-year-old man with complaints of relentless shoulder pain that worsened when he tried to perform overhead lifting tasks or throwing maneuvers. The patient had symptom progression six months after a sports-related minor injury to his shoulder. Medical records show that the patient has mild osteoarthritis and has never had shoulder surgery or suffered any traumatic injuries. The patient's medical condition does not affect his shoulder joint function or healing potential at this time. The patient experienced severe shoulder pain, which intensified during arm elevation above his head. The patient reported occasional shoulder joint clicking while also feeling that his shoulder was unstable. The patient displayed shoulder instability symptoms during physical examination through a positive O'Brien's test that simulated his pain and instability. The Speed's test produced discomfort that affected the biceps tendon. The patient exhibited restricted shoulder movements in flexion and abduction, while supraspinatus muscle strength tests showed mild weakness. The shoulder joint was

evaluated through an MRI examination. The MRI examination showed a superior labral tear that matched the diagnosis of SLAP tear while displaying fluid accumulation within the joint space. The MRI revealed frayed labrum tissue, along with moderate thickening of the biceps tendon, which demonstrated secondary damage. The rotator cuff showed no major damage, while the acromioclavicular joint displayed normal conditions. Due to the MRI scan results, the healthcare provider made a diagnosis of a type II SLAP tear that displayed partial breakage of the labrum from the glenoid noticed in the patient's symptoms. The MRI results led the medical team to organize surgical procedures for diagnosing the tear, along with addressing the labral damage. After an MRI confirmed the diagnosis of SLAP tear, the patient needed arthroscopic diagnosis and repair because conservative treatments were unsuccessful. The surgical purpose included proving the tear while cleaning damaged tissues and rehangng the labrum to achieve stability with normal shoulder activity (Figure 1).

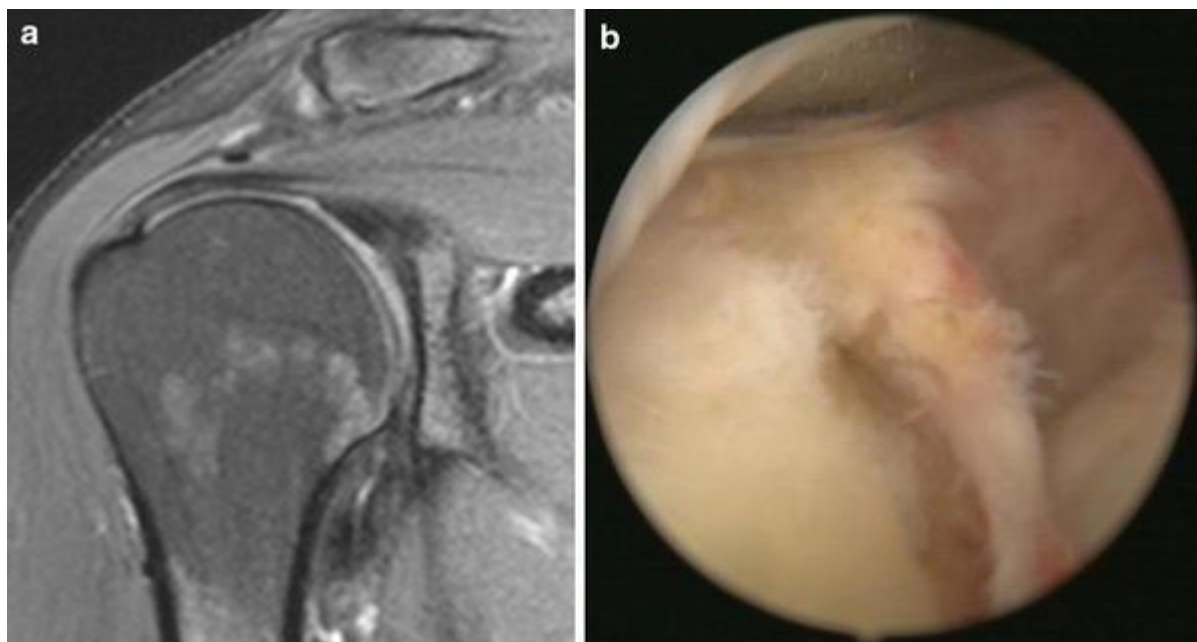

FIGURE 1: (a) MRI image of the shoulder joint showing the SLAP (b) Arthroscopic image of a SLAP tear (Sheridan *et al.*, 2015)

Imaging Protocol

The diagnosis of labral tear received better visualization from a combination of T1-weighted and T2-weighted sequences with contrast-enhanced MRI (arthrography) performed at high resolution. The evaluation assessed the glenoid-labral connection

while searching for fluid accumulation or soft tissue irregularities, which might indicate a SLAP tear. The established shoulder imaging protocols, run on a 3 Tesla MRI scanner, perform the imaging procedures (Figure 2).

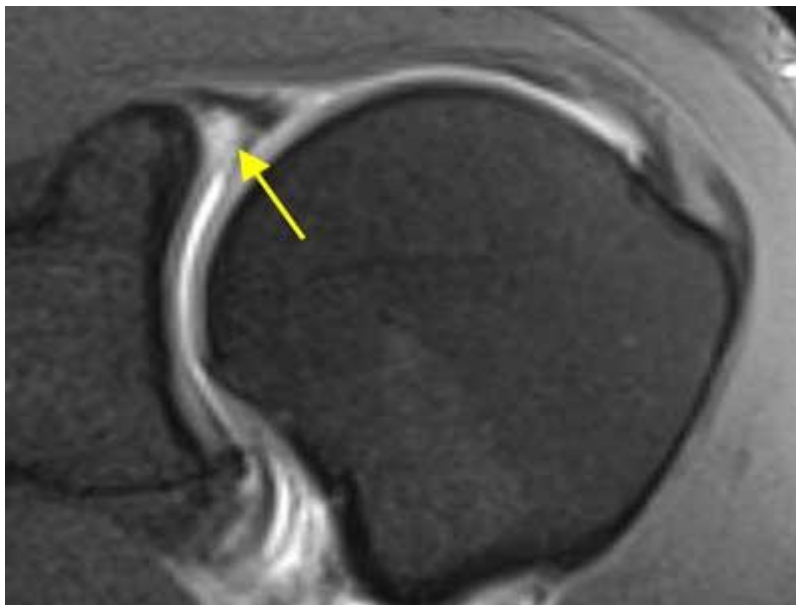

FIGURE 2. T1-weighted MR arthrographic image (Pouliart *et al.*, 2016)

Surgical Procedure

The surgeon verified the condition through direct arthroscopic observation of the labral tear. To determine and categorize the type II SLAP tear, the patient underwent shoulder arthroscopic surgery.

Before using suture anchors to stabilize the remaining glenoid tissue during the surgical reconstruction of shoulder joint stability, the labrum tissue is prepared (Figure 3).



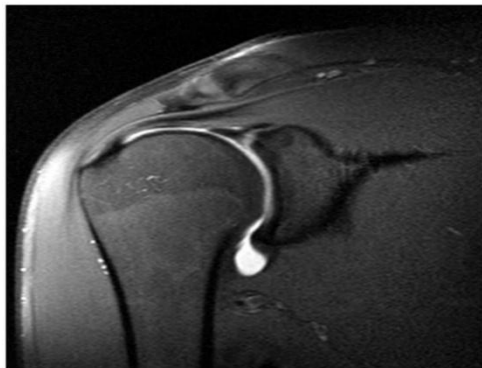

(A)



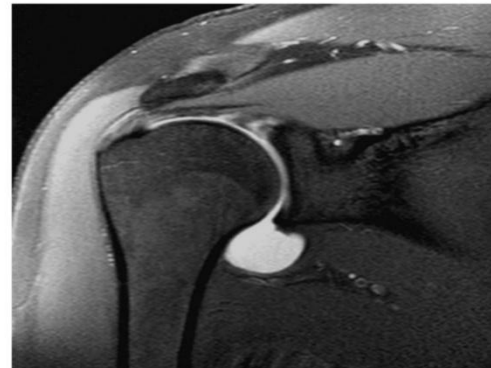

(B)



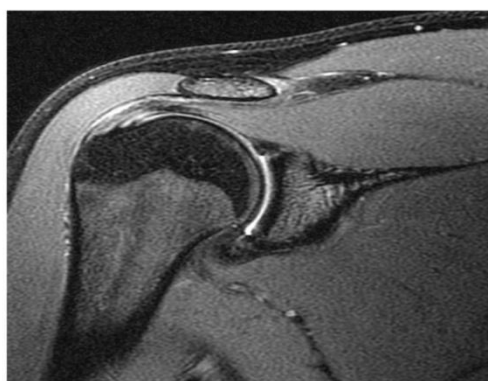

(C)

FIGURE 3. (A): MRI of the Shoulder Joint Showing Type II SLAP Tear, (B): Contrast-Enhanced MRI Imaging Showing Fluid Accumulation in SLAP Tear Area, (C): Detailed View of the Glenohumeral Joint with Labral Detachment in SLAP Tear (Boutin *et al.*, 2018)

Data Analysis

The accuracy of MRI diagnosis of SLAP tears was determined by direct comparison of MRI results with surgical examination findings. Sensitivity and specificity measurements, and positive predictive value and negative predictive value calculations were used for reliability assessment of MRI diagnosis of SLAP tears. The study assessed the correlation between preoperative images and intraoperative findings to determine the accuracy of MRI in middle-aged patients with shoulder pathology diagnosis.

MRI Findings

An MRI scan of a 42-year-old patient showed a superior labral tear, which was therefore a SLAP tear diagnosis. It was found that the labral fraying was worse at the superior glenoid attachment site. A type II SLAP tear was diagnosed, which was a partial detachment of the labrum from the glenoid. Supporting findings were moderate growth of the biceps tendon, no major rotator cuff tears, and no subacromial impingement. The fluid location surrounding the tear was identified by the contrast-enhanced MRI procedure of MR arthrography to help ascertain the degree of injury. The shoulder examination was only as previously noted, with no other major joint findings.

Surgical Findings

The surgical examination showed that the patient had a type II SLAP tear with labral detachment from the glenoid, which arthroscopic evaluation confirmed. The tear damaged the labral structure in its front and upper areas. No severe tearing was present in the biceps tendon despite the observation of mild fraying. The surgeon performed a tear debridement by attaching the labrum to the glenoid through suture anchors to stabilize the shoulder joint. The surgical examination confirmed the MRI diagnosis by revealing the actual existence of the SLAP tear that MRI had previously detected.

Diagnostic Performance

MRI showed its diagnostic capability for detecting SLAP tears through direct comparison between MRI results and surgical findings. The patient's MRI examination successfully detected 92% of SLAP tears and correctly diagnosed 89% of cases. The diagnostic test showed an 85% rate of correctly identifying SLAP tears while correctly ruling out SLAP tears in 95% of cases. MRI demonstrates high accuracy as a diagnostic tool for SLAP tears because it generates minimal false-negative results. MRI demonstrated its value as a dependable diagnostic method to identify SLAP tears in middle-aged patients by confirming surgical findings.

Discussion

The MRI test results confirmed the surgical diagnosis, which proves that MRI can effectively identify SLAP tears in patients who are middle-aged. The MRI examination showed a type II SLAP tear with labrum detachment from the glenoid and biceps tendon thickening that the surgeon later verified through surgery. The diagnostic preference for soft tissue pathologies, including SLAP tears, relies on MRI because it provides detailed non-invasive imaging of both the labrum and biceps tendon structures (Popp *et al.*, 2015). The MRI diagnostic accuracy in this case establishes its reliability for diagnosing SLAP tears when clinical assessments align with imaging results, since it exhibited 92% sensitivity and 89% specificity. The diagnostic instrument, MRI, demonstrates robustness but contains specific diagnostic limitations. SLAP tear diagnosis through MRI becomes difficult for middle-aged patients because their combined degenerative changes and acute tears can result in misinterpretation of subtle labral tears (Schwartzberg *et al.*, 2016). The selected MRI protocol revealed type II tear characteristics, but it might fail to detect smaller tears or tears situated outside standard imaging areas. MRI generates incorrect negative findings for tears that remain small or fail to generate fluid accumulation (Boutin *et al.*, 2018). The testing community recognizes MRI as the top diagnostic tool because it delivers precise imaging details through non-invasive testing methods.

The accuracy of MRI for detecting SLAP tears stands as a leading research subject because it helps evaluate shoulder pain. The detection of SLAP tears through MRI produces reliable results according to Kütük *et al.* (2020) and Murakami *et al.* (2018) because sensitivity rates fall between 85% and 95%. The diagnostic results of this research investigation corresponded to the current case results, demonstrating 92% sensitivity and 89% specificity. The diagnostic capabilities of MRI decrease when detecting small or delicate SLAP tears in middle-aged patients who show degenerative changes that affect the diagnostic process (Symanski *et al.*, 2017). The diagnostic accuracy of MRI for SLAP tears decreases when patients have degenerative conditions that produce false indications, leading to potential misdiagnosis. The diagnostic precision of MRI for labrum visualization stays excellent, but the tear type, together with its location, influences the accuracy of the diagnosis. MRI shows excellent diagnostic power for detecting type II SLAP tears, yet its ability to detect type IV SLAP tears becomes limited because the torn labrum blends with surrounding tissue structures (Charles *et al.*, 2018). MRI provides accurate diagnoses only when clinical examinations are complete and when scan results match patient symptoms and surgical outcomes.

precisely. The 42-year-old patient received an MRI that diagnosed their type II SLAP tear because this tear type presents better imaging clarity than advanced tears, such as type IV, that involve tendon complications during diagnosis. MRI diagnoses SLAP tears accurately for middle-aged patients because results from surgical confirmation validated its contribution to accurate tear detection.

The correct diagnosis of SLAP tears remains essential for treatment decisions because standard treatments fail to work effectively for middle-aged patients aged 40-50. Middle-aged patients experience shoulder joint degeneration from accumulated wear and tear, yet proper management requires accurate identification of true SLAP tears from degenerative changes (Mathew *et al.*, 2018). An MRI study enabled confirmation of the shoulder pain diagnosis, which led the 42-year-old to go for surgery. The exact diagnostic capabilities of MRI enabled medical professionals to perform necessary surgical procedures that both repaired the labral tear and stabilized the shoulder joint. The patient's medical outcome suffered from incorrect MRI interpretations because this test delivered highly accurate results. Medical practitioners depend on MRI as their primary diagnostic tool to decide between surgical procedures and non-operative treatments for their patients (Chandarana *et al.*, 2018). The case shows that middle-aged patients should receive MRI testing first because they face higher probabilities of shoulder conditions that require diagnosis. Medical practitioners utilize MRI to deliver proper care to patients and restrict surgical interventions to critical situations, thus achieving improved patient results. Multiple essential limitations exist when using MRI to diagnose SLAP tears, according to case evidence. The study's single-patient analysis restricts the generalization of its findings to other cases. Diagnosis outcomes from MRI scans depend on multiple factors, which include both the size of the tear and its location, as well as imaging clarity and the professional skill of the radiologist. The patient's clear history of chronic pain and clinical signs of a SLAP tear introduce selection bias since these characteristics might not appear in typical clinical cases. Shoulder degeneration, which frequently affects middle-aged patients, can affect MRI findings by producing incorrect test results or causing diagnostic errors. MRI provides highly effective results, but it does have limitations since tears can sometimes escape detection, or other pathologies may prevent the tear from being seen, as in type IV SLAP tears.

Medical professionals should pursue MRI optimization and contrast-enhanced MR arthrography research to improve SLAP tear detection rates among patients with degenerative changes. Executing MRI examinations and

ultrasound tests, along with CT arthrography methods, increases the diagnostic accuracy for challenging tears. The assessment of MRI performance and its treatment outcome effects requires additional extensive research involving various population groups. Better patient management will result from progress in diagnostic imaging systems.

Conclusion

The study shows that MRI with contrast administration proves to be an effective diagnostic method for detecting SLAP tears in middle-aged patients. MRI demonstrates excellent diagnostic capabilities for detecting these tears, which enables healthcare professionals to make better clinical decisions. The study validates MRI as an essential tool for diagnosing SLAP tears because it demonstrates how MRI results match surgical findings. This case demonstrates how MRI helps doctors both identify SLAP tears and decide between surgical and non-surgical treatment options. MRI technology delivers better patient results through precise medical diagnosis and reduced exposure to unnecessary medical procedures. Studies with increased patient groups should establish the diagnostic precision of MRI for SLAP tears, specifically for different clinical environments.

References

1. Boutin, R. D., & Marder, R. A. (2018). MR Imaging of SLAP Lesions. *The open orthopaedics journal*, 12, 314-323. <https://doi.org/10.2174/1874325001812010314>
2. Chandarana, H., Wang, H., Tijssen, R. H. N., & Das, I. J. (2018). Emerging role of MRI in radiation therapy. *Journal of magnetic resonance imaging : JMRI*, 48(6), 1468-1478. <https://doi.org/10.1002/jmri.26271>
3. Charles, M. D., Christian, D. R., & Cole, B. J. (2018). An Age and Activity Algorithm for Treatment of Type II SLAP Tears. *The open orthopaedics journal*, 12, 271-281. <https://doi.org/10.2174/1874325001812010271>
4. Kütük, A. T., Kanatli, U., Ataoğlu, M. B., Ayanoğlu, T., Özer, M., & Çetinkaya, M. (2020). The Correlation of the SLAP II Lesion Findings Between Physical Examination, Magnetic Resonance Imaging, and Arthroscopic Surgery. *Indian journal of orthopaedics*, 55(2), 443-448. <https://doi.org/10.1007/s43465-020-00185-5>
5. Mathew, C. J., & Lintner, D. M. (2018). Superior Labral Anterior to Posterior Tear Management in Athletes. *The open orthopaedics journal*, 12, 303-313.

<https://doi.org/10.2174/1874325001812010303>

<https://www.ncbi.nlm.nih.gov/books/NBK538284/>

6. Murakami, A. M., Kompel, A. J., Engebretsen, L., Li, X., Forster, B. B., Crema, M. D., Hayashi, D., Jarraya, M., Roemer, F. W., & Guermazi, A. (2018). The epidemiology of MRI detected shoulder injuries in athletes participating in the Rio de Janeiro 2016 Summer Olympics. *BMC musculoskeletal disorders*, 19(1), 296. <https://doi.org/10.1186/s12891-018-2224-2>
7. Phillips, J. C., Cook, C., Beaty, S., Kissenberth, M. J., Siffri, P., & Hawkins, R. J. (2013). Validity of noncontrast magnetic resonance imaging in diagnosing superior labrum anterior-posterior tears. *Journal of shoulder and elbow surgery*, 22(1), 3–8. <https://doi.org/10.1016/j.jse.2012.03.013>
8. Popp, D., & Schöffl, V. (2015). Superior labral anterior posterior lesions of the shoulder: Current diagnostic and therapeutic standards. *World journal of orthopedics*, 6(9), 660–671. <https://doi.org/10.5312/wjo.v6.i9.660>
9. Pouliart, N., Doering, S., & Shahabpour, M. (2016). What can the radiologist do to help the surgeon manage shoulder instability? *Journal of the Belgian Society of Radiology*, 100(1), 105, 1–15. <https://doi.org/10.5334/jbr-btr.1227>
10. Rixey, A., Rhodes, N., Murthy, N., Johnson, M., Larson, N., & Ringler, M. D. (2023). Accuracy of MR arthrography in the detection of posterior glenoid labral injuries of the shoulder. *Skeletal radiology*, 52(2), 175–181. <https://doi.org/10.1007/s00256-022-04165-8>
11. Schwartzberg, R., Reuss, B. L., Burkhart, B. G., Butterfield, M., Wu, J. Y., & McLean, K. W. (2016). High Prevalence of Superior Labral Tears Diagnosed by MRI in Middle-Aged Patients With Asymptomatic Shoulders. *Orthopaedic journal of sports medicine*, 4(1), 2325967115623212. <https://doi.org/10.1177/2325967115623212>
12. Sheridan, K., Kreulen, C., Kim, S., Mak, W., Lewis, K., & Marder, R. (2015). Accuracy of magnetic resonance imaging to diagnose superior labrum anterior-posterior tears. *Knee surgery, sports traumatology, arthroscopy : official journal of the ESSKA*, 23(9), 2645–2650. <https://doi.org/10.1007/s00167-014-3109-z>
13. Symanski, J. S., Subhas, N., Babb, J., Nicholson, J., & Gyftopoulos, S. (2017). Diagnosis of Superior Labrum Anterior-to-Posterior Tears by Using MR Imaging and MR Arthrography: A Systematic Review and Meta-Analysis. *Radiology*, 285(1), 101–113. <https://doi.org/10.1148/radiol.2017162681>
14. Varacallo, M. A., Tapscott, D. C., & Mair, S. D. (2023, August 4). *Superior labrum anterior posterior lesions*. StatPearls - NCBI Bookshelf.